Human Skeletal System



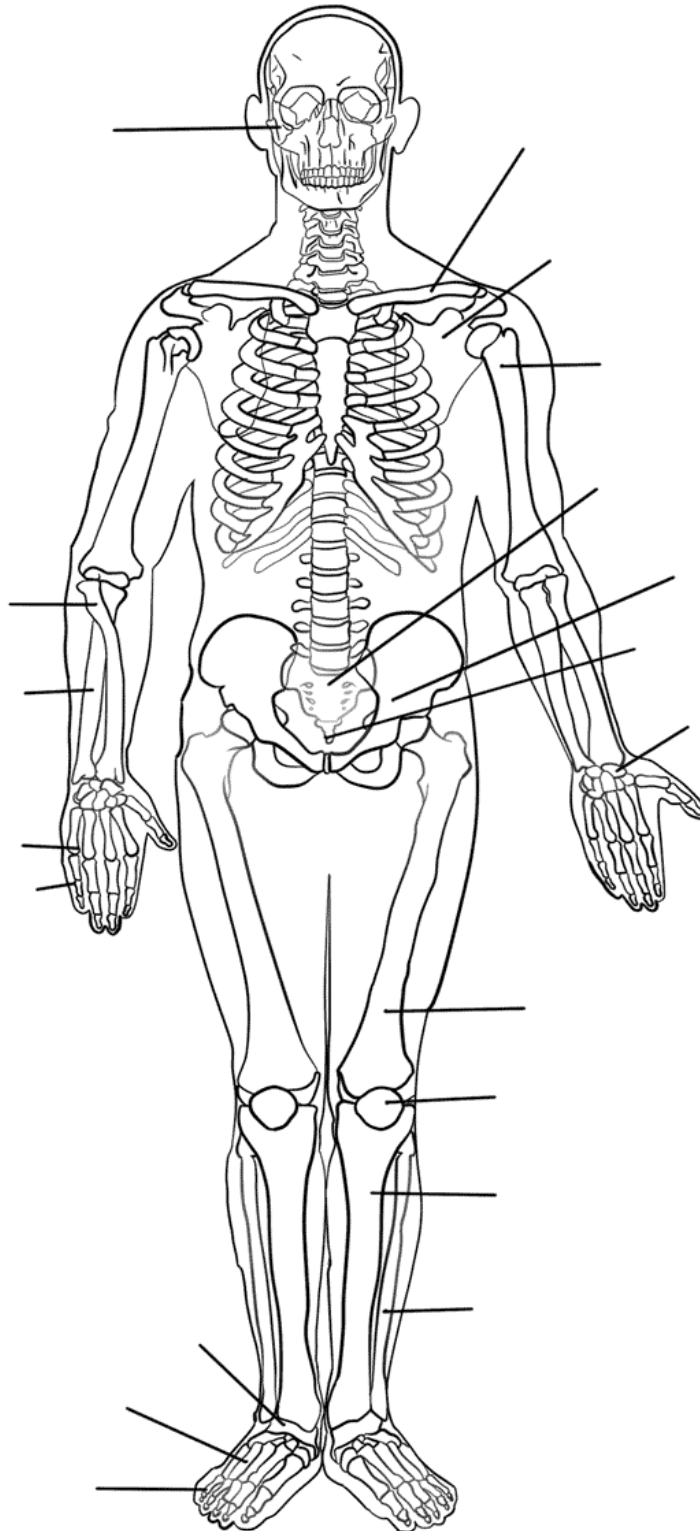

Word Bank

Ulna	Patella	Humerus	Carpal bones
Tibia	Scapula	Hip bone	Auditory ossicles
Fibula	Sacrum	Phalanges	Metatarsal bones
Femur	Coccyx	Phalanges	Metacarpal bones
Radius	Clavicle	Tarsal bones	

paint the world
SUPER
COLORING