# Human Skeletal System



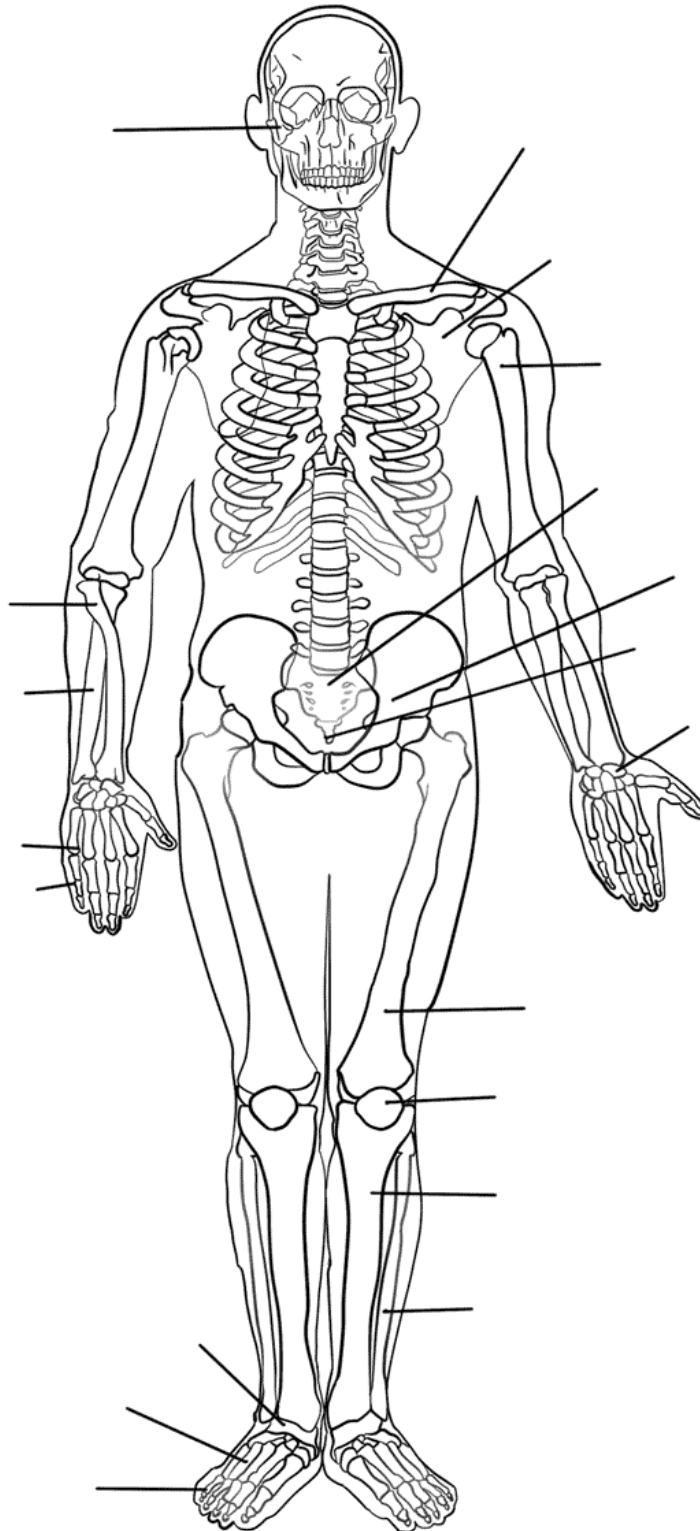

## Word Bank

Ulna	Patella	Humerus	Carpal bones
Tibia	Scapula	Hip bone	Auditory ossicles
Fibula	Sacrum	Phalanges	Metatarsal bones
Femur	Coccyx	Phalanges	Metacarpal bones
Radius	Clavicle	Tarsal bones	

paint the world  
**SUPER**  
COLORING