VEINS AND ARTERIES



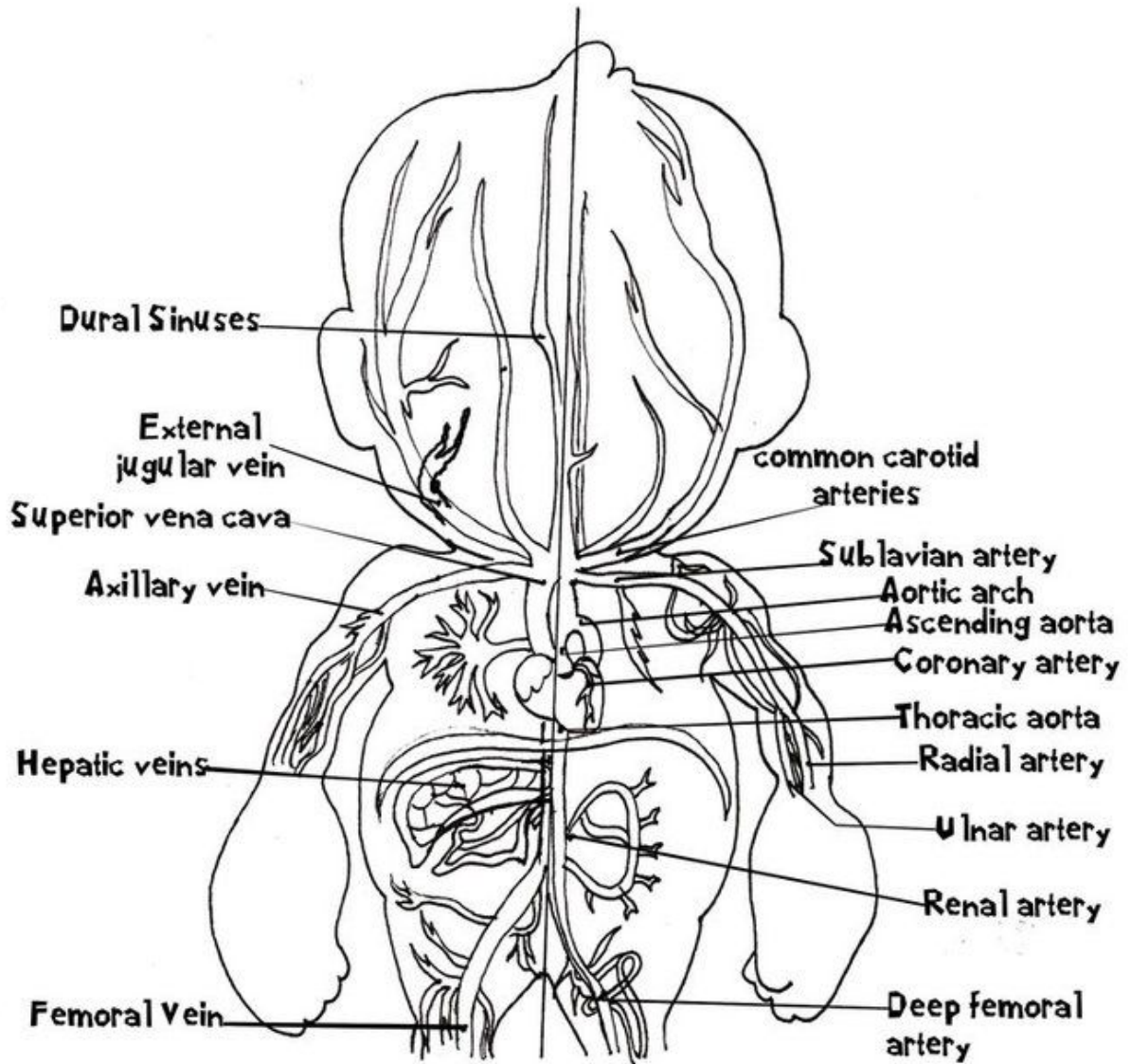

The veins, on the left are typically colored a blue color, because the blood they circulate is oxygen poor. The arteries, on the right, are typically colored red because they circulate oxygen rich blood!

